

## Erratum to “Surgical results in cases of osteoid osteoma: a single-center retrospective study”

<sup>ID</sup>Şafak Aydın Şimşek<sup>1</sup>, <sup>ID</sup>Tolgahan Cengiz<sup>2</sup>, <sup>ID</sup>Ercan Bayar<sup>1</sup>, <sup>ID</sup>Furkan Erdoğan<sup>3</sup>, <sup>ID</sup>İsmail Büyükceran<sup>1</sup>,  
<sup>ID</sup>Hüseyin Sina Coskun<sup>1</sup>, <sup>ID</sup>Nevzat Dabak<sup>1</sup>

<sup>1</sup>Department of Orthopedics and Traumatology, Faculty of Medicine, Ondokuz Mayıs University, Samsun, Türkiye

<sup>2</sup>Department of Orthopedics and Traumatology, İnebolu State Hospital, Kastamonu, Türkiye

<sup>3</sup>Department of Orthopedics and Traumatology, Amasya Sabuncuoğlu Şerefeddin Training and Research Hospital, Amasya, Türkiye

**Corresponding Author:** Şafak Aydın Şimşek, drsafakaydin@gmail.com

It has been noticed that the figure numbers on page 3 of the original published article are incorrectly numbered. We request that the text “Figure 4” be completely removed and that “Figure 5” be corrected to “Figure 4”. There is no change in the number of figures. This correction does not affect the content or results of the article. The authors apologize for this error.



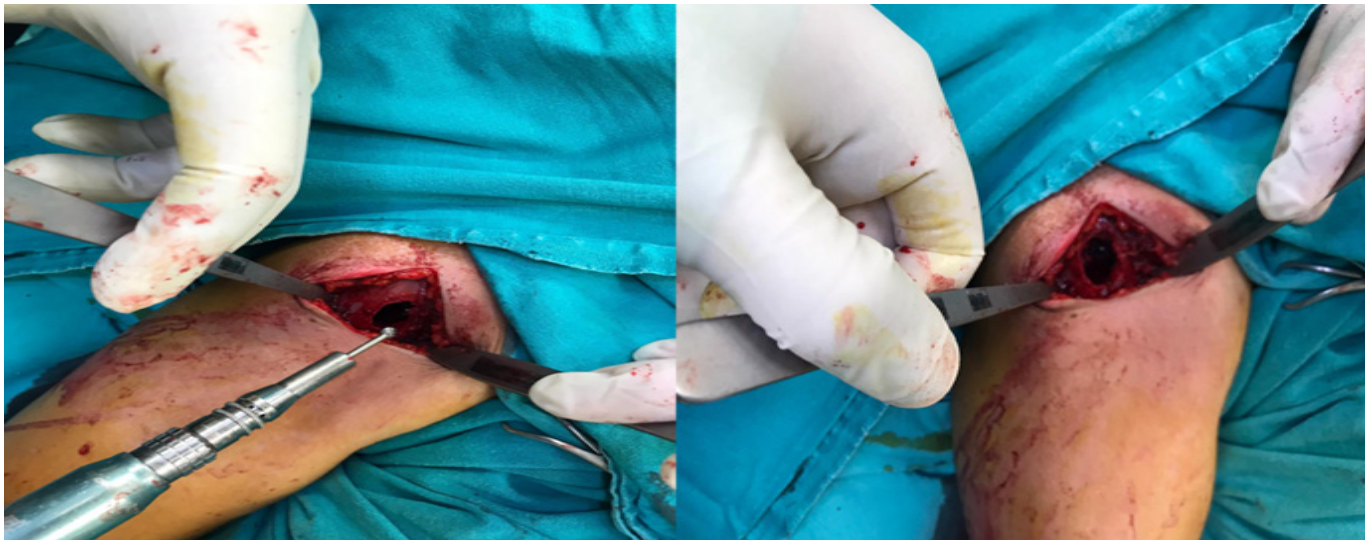

**Figure 4.** Burr-down-assisted intralesional curettage method in osteoid osteoma surgery

DOI of original article: <https://doi.org/10.51271/SOC-0011>